

**MP2118 - Osteochondroma**  
Order code: **4003.MP2118**



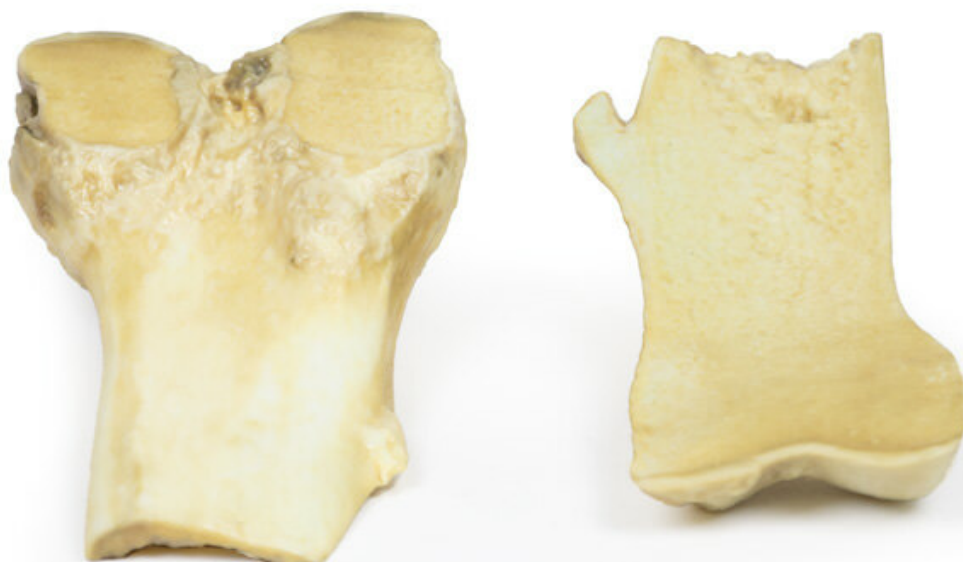

Cena bez DPH

235,00 Eur

Price with VAT

284,35 Eur

Parameters

Quantitative unit

ks

### Clinical History

A 61-year old male with prostate cancer attends pre-assessment clinic prior to a prostatectomy. Overall, he feels well with no major complaints. On review of symptoms, it is noted he has chronic pain in his right knee, which his GP called osteoarthritis. To exclude bony metastases of the prostate carcinoma, a knee x-ray is ordered, which shows a pedunculated lesion projecting from the medial aspect of the

diaphysis of the right femur. His prostatectomy goes ahead but he subsequently dies from a postoperative pulmonary embolism.

## **Pathology**

The specimen is the lower end of the patient's right femur, which has been cut in the coronal plane and mounted to display the external surfaces. A pedunculated bony protuberance 2 cm in length projects from the medial aspect of the femoral shaft 7 cm above the medial condyle. The projection is composed of normal bone with a thin cap of hyaline cartilage at the tip. This is an example of an osteochondroma.

## **Further Information**

An osteochondroma (or an exostosis) is a benign cartilaginous tumour. They are comprised of a cartilaginous capped bony protrusion from the external surface of the bone from which they arise. They are the most common benign bone tumours. Most osteochondromas occur spontaneously but they may also occur as part of multiple hereditary exostosis syndrome or post radiotherapy. They usually develop from or near the growth plate. They most commonly arise from the appendicular skeleton, especially in the lower limb around the knee or the upper limb at the proximal humerus. Men are more commonly affected than women. Symptoms vary on the site and size of the growth. Many osteochondroma remain asymptomatic. Osteochondroma lead to symptoms from the compression of surrounding neurovascular structures. They may also cause a pain from myositis or a fracture of the bony spur. They usually present in the second decade of life. They can be diagnosed with plain x-ray but MRI is the gold standard to ensure that there is no malignancy present within the growth. Hereditary exostoses are associated with mutations in the EXT1 and EXT2 genes. Reduced expression of these genes has also been seen in sporadic osteochondromas. Osteochondromas stop forming as fusion of the growth plate occurs. Treatment of excision is only if symptoms are severe. Malignant transformation to chondrosarcoma is rare in sporadic cases but more common in hereditary exostosis (5-20%).